

Diagnosis

Diagnosis: Significant atrophy of supraspinatus

FATTY INFILTRATION AND CUFF ATROPHY

Degenerative muscular changes associated with rotator cuff tears include fatty infiltration and atrophy. Increased fatty infiltration and rotator cuff atrophy are associated with increased re-tear rates as well as poorer functional outcomes following rotator cuff repair.

PATHOPHYSIOLOGY

The etiology of fatty infiltration and cuff atrophy is complex is not fully understood. Both mechanical unloading and denervation likely play a role in the development of Muscle atrophy and fatty infiltration. Retraction of the torn rotator cuff tendon may be a factor in the development of supraspinatus fatty infiltration.

Infraspinatus fatty degeneration was more closely associated with tear size and retraction [1]. Goutallier noted that infraspinatus lesions were associated with poorer functional outcomes and external rotation. The location of the supraspinatus tears was more important than tear size or retraction in the degree of fatty degeneration. The odds of having fatty degeneration decreased significantly the farther the tear was from the biceps tend [2]

The natural history of fatty infiltration is described as irreversible and, usually, progressive. In general, the natural history of fatty infiltration is one of progression. In a retrospective review of 1,688 shoulder MRI and CT studies, Melis [1] found moderate supraspinatus fatty infiltration (Goutallier stage 2) an average of 3 years after onset of shoulder symptoms (traumatic tears). Onset of moderate fatty infiltration was noted earlier in traumatic RCTs than in chronic tears (34.8 mo [P = 0.04] and 54.1 months. Severe infiltration was noted an average of 57.7 months after traumatic tears (P = 0.04) and 83.9 months after chronic progressive tears (P = 0.003). Patients had a positive tangent sign indicating severe atrophy at an average of 4.5 years after symptom onset (P = 0.001).

The natural history of massive RCTs is paradoxical. Zingg [1]retrospectively evaluated the natural history of fatty infiltration in 19 shoulders with massive RCTs at an average of 48 months after diagnosis. They noted a significant increase in tear size and glenohumeral arthritis (P = 0.014) as well as decreased acromiohumeral distance. Fatty infiltration increased by approximately one stage in all three muscles. Even so, patients maintained satisfactory shoulder function [3]

FACTS ABOUT FATTY INFILTRATION/ATROPHY:

1. **Size of the tear:** Proportional to size of the tear . When fatty infiltration was minimal (stage 0 or 1) as in small tears: Patients with massive Cuff tear and severe stage 3 or 4 fatty infiltration of the infraspinatus and teres minor

2. **Retraction of the tear:** The cross-sectional areas of the muscle may be highly and directly influenced by retraction of the tendon

3. **Duration of the tear:** For traumatic tears, the time of onset of symptoms is easier to determine than in others types (degenerative or mixed).

Moderate (Stage 2) fatty infiltration developed at an average of 4 years after the onset of symptoms. [Traumatic at 3years]

Severe fatty infiltration appeared at an average of 6 years [traumatic tear at 5 years]

4. **Onset of Fatty infiltration:** Rotator cuff tear with fatty infiltration is a progressive and infiltrative process that increases with time and fatty infiltration progresses from the **musculotendinous** junction

5. The **tangent sign** as an indirect measure of muscle atrophy, observing a positive tangent sign [Indirectly using the tangent sign on the most lateral cut of the sagittal plane where the spine appears in contact with the scapula on the MRI/CT as described by Zanetti].

The development of a tangent sign also correlated

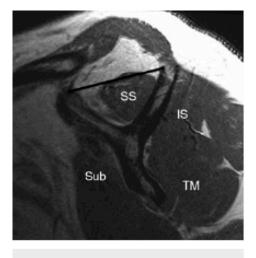

Coronal magnetic resonance image of a shoulder demonstrating a negative (almost positive) tangent sign (black line). IS = infraspinatus muscle, SS = suprascapular muscle, Sub = subscapularis muscle, TM = teres minor with the time interval between onset of symptoms and diagnosis of rotator cuff tear. With all tear types under consideration in this study, a negative tangent sign occurred at a mean of 2.5 years (30.2 months \pm 47.1 months) and a positive tangent sign at 4.5 years (55 months \pm 63.5 months) after the onset of symptoms.

Concerns about current grading systems include lack of agreement among clinicians and variability in images assessed. Given the spatial variation in fatty infiltration, single sagittal oblique images may not provide an accurate assessment of the whole rotator cuff musculature.

Classification: Goutallier/Fuchs Grading [5]

Table 4. Delay between the symptoms onset and the imaging studies for the different fatty infiltration stages (variation observed according to the onset.)

| Supraspinatus fatty infiltration | Delay onset - imaging studies (months) | | |
|----------------------------------|--|-----------------|----------------------|
| | Total | Traumatic onset | Progressive onset |
| Minimal | 23.6 ± 36.8 | 19.4 ± 37.3 | 29.5 ± 37.5 |
| Moderate | 45.7 ± 61.8 | 34.8 ± 55.7 | 54.1 ± 66.7 |
| Severe | 70.3 ± 74.2 | 57.7 ± 66.7 | 83.9 ± 80.2 |

Between minimal and moderate and between minimal and severe: P < 0.0005.

| ^ | |
|---|--|
| | |

| Goutallier Stage (CT) | Degree of Fatty Change | Fuchs Stage (MRI) | |
|-----------------------|-----------------------------------|-------------------|--|
| 0 | Normal muscle (no fatty deposits) | т | |
| Ι | Some fatty streaks present | 1 | |
| II | More muscle than fat | II | |
| III | Equal muscle and fat | Ш | |
| IV | More fat than muscle | 111 | |

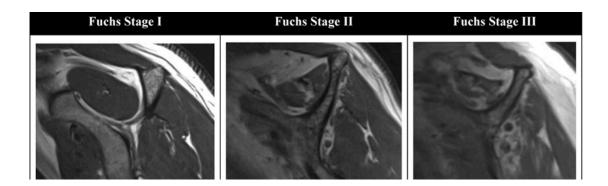

Age and Fatty infiltration Clin Orthop Relat Res (2010) 468:1498–1505

Table 3. Fatty infiltration (FI) stages according to age class (p < 0.0005)

| Supraspinatus fatty infiltration | Age | | | |
|----------------------------------|------------------------|-----------------------------|-------------------|--|
| | 50 years or younger | Between 50 and 60 years old | 60 years or older | |
| Minimal | 90% | 73% | 47% | |
| Moderate | 9% | 24% | 41% | |
| Severe | 1% | 3% | 12% | |

RESEARCH

1. J Orthop Research. Vol 23: 254, 2005

Muscular changes following tendon tear occur highly asymmetrically: The muscle portion originating from the fascia primarily atrophies; the portion originating from the scapula primarily undergoes fatty infiltration. Muscular changes are not simply a consequence of muscle disuse, but dependent on architectural changes in the muscle.

 Muscle atrophy too has been found to be a poor prognosticator after rotator cuff repair. Am J Sports Med 2007;35:719-28.

Muscle atrophy and fatty infiltration of the rotator cuff muscles, particularly of the infraspinatus, play a significant role in determining functional outcome after cuff repair. Tear size appears to have the most influential effect on repair integrity. A successful repair **did not lead to improvement or reversal of muscle degeneration and a failed repair resulted in significantly more progression.** In

general, healed repairs demonstrated minimal progression.

3. J Shoulder Elbow Surg. 2010 Jul;19(5):757-6: Natural history

Muscular fatty infiltration (FI) represents an important prognostic factor in rotator cuff repair. Medium FI appeared on average 2 and half years after the onset of symptoms, and severe FI appeared at an average of 4 years after symptom onset.

 Optimizing the Management of Rotator Cuff Problems: J Am Ass Orthop Surg: [June 2011, Vol 19, No 6, 373]. This clinical practice guideline was approved by the American Academy of Orthopaedic Surgeons (AAOS) on December 4, 2010.

[Quoted my own publication: 42. Pai VS, Lawson DA: Rotator cuff repair in a district hospital setting: Outcomes and analysis of prognostic factors. J Shoulder Elbow Surg 2001;10(3):236- 241]

REFERENCES

1. J Am Acad Orthop Surg 2013;21: 613-623

2. J Bone Joint Surg Am 2010;92(4):829-39

- **3.** J Bone Joint Surg Am 2007;89(9): 1928-1934.
- 4. J Shoulder Elbow Surg (2012) 21, 175
- 5. Clin Orthop Relat Res (2010) 468:1498–1505
- 6. J Bone Joint Surg . 92-A: 13:2276, 2010