# THE DIAGNOSIS AND MANAGEMENT OF SPONTANEOUS AND POST-ARTHROSCOPY OSTEONECROSIS OF THE KNEE

## Abstract

Spontaneous osteonecrosis of the knee (SPONK) and osteonecrosis in the postoperative knee (ONPK) are two clinical entities that have the potential to cause significant morbidity in affected patients. Needs to maintain a high index of suspicion for these disorders since early diagnosis and treatment Secondary osteonecrosis associated with alcohol consumption, corticosteroid use, sickle cell disease, and other described risk factors.

#### Spontaneous Osteonecrosis of the Knee (SPONK)

A disorder of uncertain etiology

Classically described as a focal lesion occurring in the medial femoral condyle in V/VI decade.

Females affected almost three to five times more than males.

Sudden onset of severe pain localized at the medial aspect

Although a traumatic etiology has been implicated in spontaneous osteonecrosis of the knee, only a minority of patients recall a specific injury that precipitated their symptoms.

Acute phase pain will either gradually resolve or become chronically debilitating.

## **Clinical Evaluation**

Typically the first 6 to 8 weeks following symptom onset, will demonstrate a small to moderate effusion with limitation of range of motion secondary to pain and associated muscle spasm. Palpation will often elicit a localized area of tenderness over the medial femoral condyle just proximal to the joint line in the flexed knee. Although the medial femoral condyle is most commonly affected in spontaneous osteonecrosis of the knee, lesions involving the medial tibial plateau, the lateral femoral condyle, and rarely the patella have also been reported.

#### Etiology

? traumatic and vascular.

As a consequence of micro fractures occurs in weak subchondral bone secondary to minor trauma. It has been suggested that following an episode of trauma to the knee, fluid enters the intercondylar region filling the potential space created by the subchondral micro fractures in the femoral condyle. This fluid increases the intraosseous pressure in the area leading to focal osseous ischemia and eventual necrosis.

Recently, researchers have questioned this theory as the mechanism of SPONK. Mears and coworkers performed histopathology evaluation of specimens taken from 24 patients diagnosed with spontaneous

osteonecrosis of the knee and found that only 1 case had evidence of bone necrosis present. 75% of specimens in this study had demonstrable osteoporosis, implying that osteonecrosis was more of a secondary phenomenon following insufficiency fracture rather than the primary mechanism of the disease.

Where a vascular etiology continues to be the dominant theory: Evaluation of the coagulation profiles of patients affected with SPONK is necessary to determine whether this mechanism is present in the pathogenesis of the disease.

Recently, the presence of a medial meniscal tear has been proposed as a potential third etiology behind the development of spontaneous osteonecrosis of the knee [6,7,8]. It has been suggested that increasing the load experienced in the femoral condyle and predispose patients to the develop ONPK.

# **Radiographic Evaluation/Staging**

X ray : AP, lateral, and skyline or Merchant view.

halo in addition to subtle flattening of the involved femoral condyle.

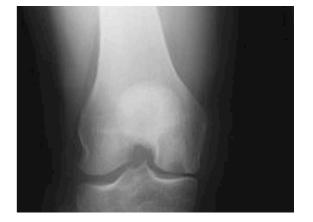

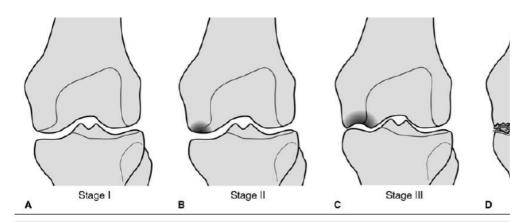

Ficat staging of knee osteonecrosis, demonstrating the progression from precollapse lesions to la cortical bone collapse. **A**, Stage I, no radiographic evidence of knee osteonecrosis. The femoral of normal, with no sclerosis and maintained curvature. **B**, Stage II, signs of mottled sclerosis are evidence of the bone remains intact. **C**, Stage III, the presence of a crescent sign is indicative of which defines this stage. **D**, Stage IV, collapse of the subchondral bone. (Copyright Sinai Hospita Baltimore, MD.)

## 2. CT Scan

3. **MRI:** All the cases of post arthroscopy osteonecrosis were associated with chondral and meniscal, mainly medial meniscal pathology. The implication is therefore that an elderly patient with a painful gonarthrosis scheduled for meniscal surgery who has not undergone preoperative 3-phase spect scintigraphy or

MRI, may be facing arthroscopic surgery with an undiagnosed early onset spontaneous osteonecrosis of the knee. The routine use of preoperative imaging to exclude spontaneous onset osteonecrosis in this patient population could be a valid preoperative preventative strategy.

## Prognosis

1. On AP view, < 1 cm is better

2. Greater than 5 cm<sup> $^{2}$ </sup> were considered to have a poor prognosis.

3. A serpiginous low signal line, delineating the necrotic area from the adjacent area of bone marrow edema. It has been suggested using gadolinium enhanced MRI suggest the extent of osseous activity and turnover at the edges of the lesion indicative of healing potential.

## **Clinical Course**

A typical increases in severity at night, and has a significant impact on the patient's daily activities. The intense pain associated with the acute phase of SPONK may last up to 6 weeks at which point the extent of the patients' symptoms divides them into two main groups. Those who will end up with a satisfactory outcome will typically report improvement in their pain and intermittent swelling after the 6 week time point, although mild symptoms with activity may continue for up to 12 to 18 months.

Eventually develop osteoarthritic changes in the involved compartment. Insall and colleagues reported that at 2 years of follow-up, almost all patients with osteonecrosis of the knee had evidence of at least grade I osteoarthritis with joint space narrowing.

Patients in the poor prognosis group often never report improvement in their knee function or extent of pain. Serial imaging will often demonstrate a rapid progression with collapse and the subsequent development of degenerative changes in the affected compartment.

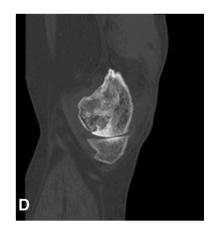

#### Post-Arthroscopy Osteonecrosis of the Knee

Arthroscopic meniscectomy, leading to ON be referred to as post-meniscectomy osteonecrosis of the knee. However, more recently, osteonecrosis lesions have been noted to occur following other arthroscopic procedures including chondroplasty and anterior cruciate ligament reconstruction.

At the present time, ONPK following arthroscopic meniscectomy has been described in 9 clinical studies including a total of 47 patients [4].

ONPK tends to affect younger patients (mean: 58 years)

An equal gender distribution (23 females and 24 males).

Lesions of ONPK predominantly affect the medial femoral condyle 82%.

Concomitant chondral lesions in the region of the meniscal tear were reported to exist in 65% of patients who went on to ONPK.

Cases of persistent or worsening symptoms after knee arthroscopy need to be considered for the possibility of an evolving osteonecrosis lesion; a diagnosis that needs to be distinguished from SPONK, bone marrow edema syndrome, and recurrent meniscal tear.

## **Clinical Evaluation**

At the present time, the exact etiology of osteonecrosis in the postoperative knee has yet to be fully elucidated.

1. Altered knee biomechanics following meniscectomy: Demonstrating evidence of subchondral insufficiency fractures with bony necrosis present distal to the fracture site.I

2. The pathologic articular cartilage in the affected compartment has increased permeability to arthroscopic fluid. This increase in fluid permeability may also occur following the instrumentation of the articular surface, during shaving chondroplasty, or with inadvertent contact of arthroscopic instruments with the femoral condyle during meniscectomy. Influx of arthroscopy fluid may cause subchondral edema and subsequent osteonecrosis from increased intraosseous pressure.

## **Radiographic Evaluation/Staging**

While a bone scan will often be positive in cases of ONPK, with a high level of sensitivity for changes in local osseous vascularity, its specificity and spatial resolution is poor.

The diagnosis of osteonecrosis in the postoperative knee is dependent on an MRI of the affected joint, with two specific criteria that need to be filled:

1. the absence of osteonecrosis on preoperative MRI performed 4 to 6 weeks after the onset of symptoms

2. a time association between the arthroscopic procedure and the development of a suspicious bone

marrow edema pattern on postoperative MRI.

"window period" of SPONK, between symptom onset and MRI evidence of signal changes. Most investigators report using a period of 4 to 6 weeks following the development of symptoms as sufficient time for radiographic evidence of SPONK to be present.

Magnetic resonance images obtained in the early stages of ONPK will demonstrate a non-specific, large area of bone marrow edema in the femoral condyle, ipsilateral to the prior meniscectomy with heterogenous signal present on T2 imaging. By 3 months postoperatively, the extent of edema typically decreases and MRI findings in cases of ONPK are similar to those seen in cases of SPONK with T1 imaging showing a discrete low signal area surrounded by an area of intermediate signal intensity. A line of low signal is often present at the margin of the lesion, delineating the necrotic area from the adjacent area of bone marrow edema. T2 images will typically show a high signal intensity at lesion edge in the region of the bone marrow edema. As the lesion progresses to its final stages, bone sequestration may be present with a surrounding high signal rim along with condylar flattening and the possibility of loose body development.

In contrast to the correlation of clinical course and prognosis with the size of the lesion in SPONK, this correlation has been less reliable in cases of ONPK. Where rapid progression of disease occurred in even small areas of postoperative bone marrow signal changes.

## **Pathology Findings**

Pathology is same as SONK. Continued weightbearing loads lead to subchondral fracture and collapse with eventual disruption of the overlying cartilage, heralded as the crescent sign on radiographs. Abnormal loading secondary to a flattened, incongruous articular surface leads to the development of degenerative joint disease and the pathologic changes characteristic of osteoarthritis.

## **Treatment Options for SPONK and ONPK**

These range from non-operative and pharmacologic treatment to joint-preserving operative procedures and joint arthroplasty. As these diseases are relatively rare, a validated treatment algorithm has yet to be developed, and management is taken on a case-individualized basis.

## Non-Operative Treatment/Pharmacologic Therapy

- 1. Protected weightbearing with crutches
- 2. Coupled with analgesics and anti-inflammatory medication

In cases of SPONK, good to excellent results have been reported following non-operative management if the lesion size is small (less than 40% of the width of the femoral condyle). Resolution of the lesion was evident on follow up MRI in 19 of the 20 patients at a mean of 8 months (range: 3 to 18 months).

As the lesion size and stage increases, the success of non-operative treatment for cases of SPONK becomes less reliable.

Alendronate has shown efficacy in relieving pain and reducing the incidence of collapse in cases of femoral head osteonecrosis. Further study is required to determine if these medical interventions will effectively alter the clinical course in cases of SPONK and ONPK.

#### **Arthroscopic Debridement**

The use of arthroscopic debridement in the management of SPONK and ONPK has limited applications.

While retrograde drilling may stimulate revascularization within the lesion, the potential for damage to the intact articular surface and the difficulty associated with accurately localizing the focus of the lesion in the precollapse stage makes antegrade drilling or core decompression a more attractive treatment option.

#### **Core Decompression**

Some investigators recommended core decompression as a useful treatment option for early stage osteonecrosis of the knee. However, it is important to note that these reports lacked control groups.

## **High Tibial Osteotomy**

Appropriately selected patients with SPONK or ONPK may be managed with a high tibial osteotomy as a joint-preserving treatment option. Typically reserved for younger, active patients, high tibial osteotomy can function to offload the affected femoral condyle by shifting the weightbearing axis laterally. Johnson and associates reported 2 cases of ONPK treated with high tibial osteotomy, 1 case was performed 8 months and the other 10 months after the index arthroscopic medial meniscectomy; however, clinical outcome and follow up were not described.

#### **Knee Arthroplasty**

For patients in whom joint-preserving treatments fail to provide symptomatic improvement and in those with large or advanced lesions, knee arthroplasty is the treatment of choice. Depending on patient factors, lesion characteristics and the condition of the remainder of the joint, unicompartmental arthroplasty or standard total knee arthroplasty may be utilized.

Studies have shown better outcomes of TKA for cases of SPONK. In a series of 32 total knee arthroplasties performed in 30 patients, of which 8 were done as treatment of SPONK

## AN UNSOLVED DILEMMA

Arthroscopic debridement of a torn degenerative meniscus in an elderly arthritic patient may not only be of no benefit, but may make the patient much worse.

The clinical combination of early onset osteonecrosis and an adjacent torn meniscus remains an unsolved dilemma For the arthroscopic surgeon, and poses many questions:

Is osteonecrosis a predictable and preventable outcome of arthroscopic debridement of a torn degenerative meniscus in an arthritic knee?

Is the osteonecrosis the main and pre existing pathology, and the torn meniscus an incidental finding? Is the torn meniscus the main pathology, and the osteonecrosis a consequence of weight bearing on the torn meniscus?

Is the osteonecrosis a complication of the arthroscopic surgical technique itself?

Will removal of the torn meniscus in the presence of the osteonecrosis in any way improve the dismal predictable outcome of a non intervention strategy?

What is the recommended treatment strategy, and what treatment plans should be avoided?

Although spontaneous onset osteonecrosis and post arthroscopic osteonecrosis appear to have many clinical similarities, review of the published cases showed some significant differences. Both conditions have similar symptoms, signs and imaging studies.

The diagnosis of post arthroscopic osteonecrosis would then be one made in retrospect only, ie the presence of post operative osteonecrosis with the absence of osteonecrosis in the pre arthroscopic imaging studies.

No evidence-based criteria appear to exist so far enabling the arthroscopic surgeon to reliably predict or prevent true post arthroscopic knee osteonecrosis. However it is prudent to be aware of this rare complication of arthroscopic surgery in the elderly knee patient, and to make it a routine part of the preoperative discussion with these patients.

The treatment options in the event of increased awareness leading to early diagnosis of post arthroscopic

osteonecrosis in stage 1 or 11, include prolonged non weight bearing and standard analgesics. The use of NSAID's and intra articular steroids are contra indicated as they could make matters worse. Second look arthroscopy should be avoided. In late stage 111 and 1V, salvage surgery (TKR) is the only recourse.

Characteristic	Secondary ON	Spontaneous ON of the Knee	Postarthroscopic ON
Age	Typically <45 years	≥50 years	Any
Sex	More likely in men than women	Female-to-male ratio of 3:1	No predilection
Bilaterality	>80%	<5%	Never
Other joint involve- ment	>90% (hip, shoulder, ankle)	No	No
Associated risk factors	Direct causes: trauma, caisson disease, chemotherapy, Gaucher disease, radiation. Indirect causes: alcohol abuse, coagula- tion abnormalities (thrombophilia, hypofibrinolysis), corticosteroid use, inflammatory bowel disease, organ transplant, systemic lupus erythematosus, smoking.	Idiopathic, chronic mechanical stress, or microtrauma	Meniscectomy, cartilage débride- ment, anterior cruciate ligament reconstruction, laser or radiofrequency-assisted surgery
Proposed pathogenic mechanisms	Direct cell injury Restriction or occlusion of blood supply Increased intraosseous pressure	Weight-bearing articular surface subjected to altered stresses as the result of subchondral fracture Vascular compromise to subchon- dral bone, resulting in osseous ischemia and subsequent edema Osteoarthritis variant	Abnormal loading leading to chon- dral injury, inflammation, edema, and intraosseous pressure Abnormal loading leading to microfracture and abnormal blood circulation Direct thermal or photoacoustic in- jury via laser or radiofrequency- assisted arthroscopy
Pathologic findings	Necrotic bone	Fibrotic bone, healing fracture, os- teopenia, osteoarthritis, necrosis found only at the distal end of the fractured segment	Fibrotic bone and healing fracture. Necrotic bone after direct thermal or acoustic injury.

# Comparison of Clinical Presentation and Etiology in Knee Osteonecrosis

#### Reference

1.Strauss :post-arthroscopy osteonecrosis of the knee. Bull NYU Hosp Jt Dis. 2011;69(4):320-30.

2. Pape D, Seil R, Anagnostakos K, Kohn D. Postarthroscopic osteonecrosis of the knee. Arthroscopy. 2007;23-4:428-38.

3. Faletti C, Robba T, de Petro P. Postmeniscectomy osteonecrosis. Arthroscopy. 2002;18-1:91-4.

4. Brahme SK, Fox JM, Ferkel RD, et al. Osteonecrosis of the knee after arthroscopic surgery: diagnosis with MR imaging. Radiology. 1991;178-3:851-3.

5. Athanasian EA, Wickiewicz TL, Warren RF. Osteonecrosis of the femoral condyle after arthroscopic reconstruction of a cruciate ligament. Report of two cases. J Bone Joint Surg Am. 1995;77(9):1418-22.

6. Norman A, Baker ND. Spontaneous osteonecrosis of the knee and medial meniscal tears. Radiology. 1978;129(3):653-6.

7. Muscolo DL, Costa-Paz M, Ayerza M, Makino A. Medial meniscal tears and spontaneous osteonecrosis

of the knee. Arthroscopy. 2006;22-4:457-60.

- 8. Robertson DD, Armfield DR, Towers JD, et al. Meniscal root injury and spontaneous osteonecrosis of
- the knee: an observation. J Bone Joint Surg Br. 2009;91(2):190-5.
- 9. Post arthroscopy osteonecrosis. Lowe. Current concept. Arthroscopy
- 10. J Am Acad Orthop Surg 2011;19: 482-494